



Clinical Image

Exclusive Image Gallery on Human Spinal Cord Regeneration

Giselher Schalow*

MD, PhD, Untere Kirchmatte 6, CH-6207 Nottwil, Switzerland

Received: 22 May, 2019

Accepted: 15 June, 2019

Published: 16 June, 2019

*Corresponding author: Giselher Schalow, Professor, Untere Kirchmatte 6, CH-6207 Nottwil, Switzerland, E-mail: g_schalow@hotmail.com

<https://www.peertechz.com>



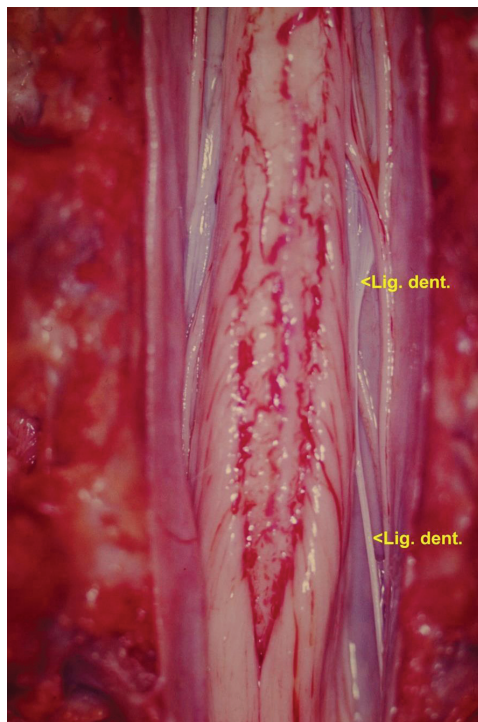

Figure 4: Caudal part of the human spinal cord from the dorsal side. Lig. dent. = denticulate ligament. Dissection of the Author.

Copyright: © 2019 Schalow G. This is an open-access article distributed under the terms of the Creative Commons Attribution License, which permits unrestricted use, distribution, and reproduction in any medium, provided the original author and source are credited.

Citation: Schalow G (2019) Exclusive Image Gallery on Human Spinal Cord Regeneration. Imaging J Clin Medical Sci 6(1): 004-004.
DOI: <http://doi.org/10.17352/2455-8702.000043>