

Clinical Image

Exclusive Image Gallery on Human Spinal Cord Regeneration

Giselher Schalow*

MD, PhD, Untere Kirchmatte 6, CH-6207 Nottwil, Switzerland

Received: 22 May, 2019

Accepted: 15 June, 2019

Published: 16 June, 2019

*Corresponding author: Giselher Schalow, Professor, Untere Kirchmatte 6, CH-6207 Nottwil, Switzerland, E-mail: g_schalow@hotmail.com

<https://www.peertechz.com>

Segmental innervation of the skin

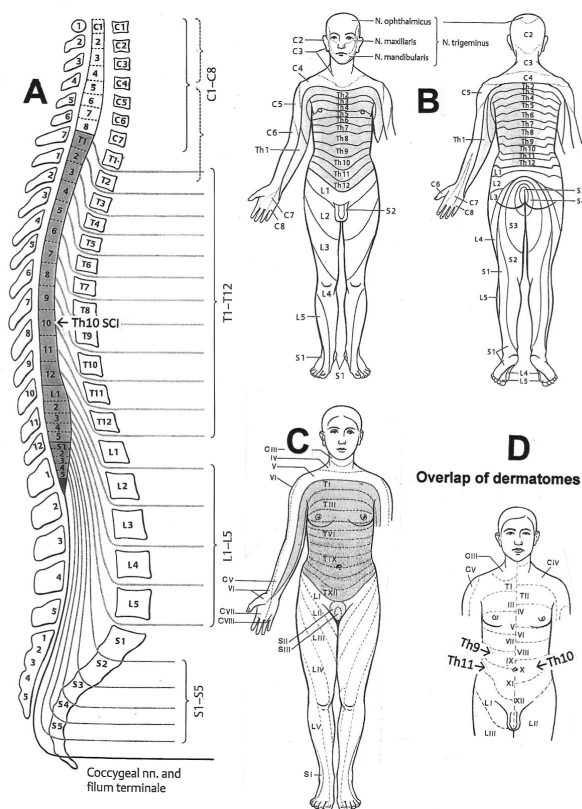

Figure 2: Spinal cord (A) and dermatome segments (B-D). The segmental innervation of the skin in B is according to Hansen-Schliack and in C after Keegan and Garret. The overlap of dermatomes (D) is according to Foerster. Note the different location of the T1 dermatome in B and C. There is variation of the segmental skin innervation especially in the lower sacral range.

Copyright: © 2019 Schalow G. This is an open-access article distributed under the terms of the Creative Commons Attribution License, which permits unrestricted use, distribution, and reproduction in any medium, provided the original author and source are credited.