## Peertechz



Clinical and Medical Sciences



001

## **Clinical Image**

## **Exclusive Image Gallery on Human Spinal Cord Regeneration**

## **Giselher Schalow\***

MD, PhD, Untere Kirchmatte 6, CH-6207 Nottwil, Switzerland

Received: 22 May, 2019 Accepted: 15 June, 2019 Published: 16 June, 2019

\*Corresponding author: Giselher Schalow, Professor, Untere Kirchmatte 6, CH-6207 Nottwil, Switzerland, E-mail: g\_schalow@hotmail.com

https://www.peertechz.com

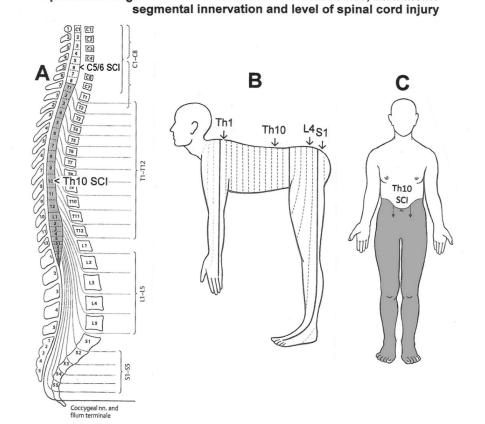

Spinal cord segments in relation to the vertebral bodies, dermatome

Figure 1: A. Spinal cord segments and their relation to the vertebral bodies. Note the Ascensus of the spinal cord, giving rise to the long cauda equina nerve roots. B. Approximate segmental innervation of the skin. C. Below the spinal cord injury level there is loss of sensitivity and loss of connectivity to muscle and other functions.

Copyright: © 2019 Schalow G. This is an open-access article distributed under the terms of the Creative Commons Attribution License, which permits unrestricted use, distribution, and reproduction in any medium, provided the original author and source are credited.