## Imaging Journal of Clinical and Medical Sciences Peertechz



ISSN: 2455-8702

## **Clinical Image**

## Bilateral Congenital Colobomas and Vitiligo in a Blind Middle Aged Female

Tariq Khurram<sup>1\*</sup>, Farhangi Arezo<sup>2</sup> and Rana Fauzia<sup>3</sup>

<sup>1</sup>Tariq, Khurram, MD, Internal Medicine, University of Florida, USA

\*Corresponding author: Khurram Bilal Tariq, MD, University of Florida, Department of Internal Medicine, 653 West 8th Street, Box L 18, Jacksonville, FL 32209, USA, Tel: 904-244-3093; E-mail: Khurram.Tariq@jax.ufl.edu

Received: June 27, 2014; Accepted: July 02, 2014; Published: July 03, 2014

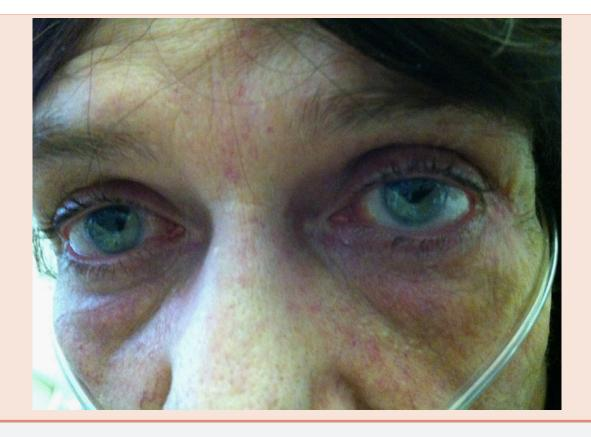

<sup>&</sup>lt;sup>2</sup>Farhangi, Arezo, MD, Internal Medicine, Semnan University of Medical Sciences, Iran

<sup>&</sup>lt;sup>3</sup>Rana, Fauzia, MD, Internal Medicine, University of Florida, USA